

J Anal Res Clin Med, 2019, 7(3), 100-3. doi: 10.15171/jarcm.2019.018, http://journals.tbzmed.ac.ir/JARCM





Case Report

A case of acute disseminated encephalomyelitis (ADEM)

Saba Nemati-Ahmadabad¹, Sheida Shaafi², Seyedpouya Paknezhad*³, Mahboob Pouraghaei³

Article info

Article History: Received: 6 July 2019 Accepted: 10 July 2019 ePublished: 10 Sep. 2019

Keywords:

Acute Disseminated Encephalomyelitis; Demyelinating Diseases; Vaccination

Abstract

Introduction: Acute disseminated encephalomyelitis (ADEM) is an uncommon monophasic idiopathic inflammatory demyelinating disease. ADEM typically presents with non-specific symptoms including nausea, vomiting, fever, and headache. This then progresses to neurological deficits such as motor weakness, altered sensorium, and often significant morbidity or mortality. Typically, the infectious insult is thought to be in transient viral infection or vaccination.

Case Report: We describe a case of ADEM in a 15-year-old girl that came to emergency department with dizziness and general weakness; she was unable to speak, and lethargic, with no positive past history. Her laboratory tests and spiral brain computed tomography (CT) scan were normal. She was admitted to neurology ward, and threated with high-dose corticosteroids. Our patient responded well to corticosteroids.

Conclusion: In patients with neurologic deficits in emergency department, the physician must think about ADEM although it is rare.

Citation: Nemati-Ahmadabad S, Shaafi S, Paknezhad S, Pouraghaei M. A case of acute disseminated encephalomyelitis (ADEM). J Anal Res Clin Med 2019; 7(3): 100-3. Doi: 10.15171/jarcm.2019.018

Introduction

Acute disseminated encephalomyelitis immune-mediated (ADEM) is an demyelinating disorder of central nervous system (CNS), characterized clinically by new-onset polyfocal neurologic symptoms including encephalomyelitis, coupled with neuroimaging evidence of multifocal demyelination. **ADEM** is classically considered a monophasic illness, with the highest incidence in early childhood. The first descriptions of an ADEM-like disorder with recognition of a temporal relationship to infections (especially smallpox and measles) goes back to the 18th century.1

ADEM is a rare disease with an estimated annual incidence rate of 8 per 1000000.² It presents as an autoimmune demyelinating disease of the CNS triggered by a recent infections process in most but not all cases.³

ADEM typically presents with brain edema, perivenous infiltration of lymphocytes, macrophages, or neutrophils, and perivenous swelling with demyelination.

Patients typically present with rapid deterioration of symptoms including altered mental status, motor deficits, ataxia, nystagmus, seizures, and headache.

It is proposed to occur due to myelin autoantigens (myelin basic protein, proteolipid protein, and myelin oligodendrocyte protein) sharing antigens with those of an inciting pathogen.⁴ These infectious antibodies crossreact with myelin autoantigens, and result in diffuse encephalomyelitis.^{4,5}

We report a 15-year-old girl student, admitted to the emergency department of the Imam Reza educational hospital, Tabriz, Iran, complaining of lethargy feeling, gate imbalance, headache, dizziness, and diplopia.

^{*} Corresponding Author: Seyedpouya Paknezhad, Email: pooya.paknejad@gmail.com



© 2019 The Authors; Tabriz University of Medical Sciences

¹ Department of Emergency Medicine, School of Medicine, Tabriz University of Medical Sciences, Tabriz, Iran

² Department of Neurology, School of Medicine, Tabriz University of Medical Sciences, Tabriz, Iran

³ Emergency Medicine Research Team, School of Medicine, Tabriz University of Medical Sciences, Tabriz, Iran

The diagnosis was ADEM.

Case Report

The case was a 15-year-old girl student came to our hospital with her family, and her chief complaint was dizziness and general weakness; she was unable to speak. Her mother said that 2 hours before they came to the hospital, she was fully healthy; then slowly she began to weakened, then became generally weak, and had no speech communications; so her family got worried, and transferred her to the hospital.

In emergency department, she was on bed, did not move, and had no speech communications. Her mother said that she had a headache with dizziness, and examinations told that she was febrile (38.3 °C).

Generally, she was week and lethargic, her Glasgow coma scale (GCS) was 14-15, and had gait imbalance; she had fine nystagmus of both eyes.

Her past medical, familial, and social history was negative.

Her plantar reflex was ablated, and other neurologic examinations were normal; she did not have any sensitivity to folly catheter placement, and her vital signs were stable.

First, as we suspected drag toxicity, we checked routine laboratory test including electrolytes. Test results were as white blood cell (WBC) of 16800 per microliter with 84.9% neutrophils, and blood sugar (BS) of 133 mg/dl; but the urine toxicology was negative.

In emergency department, spiral brain computed tomography (CT) scan was done, that was normal without pathologic findings. Then lumbar puncture was done, and the result was as red blood cell (RBC) of 1350 per microliter, WBC of low than 10 per microliter, glucose of 61 mg/dl, lactate dehydrogenase (LDH) of 19 mg/dl, and protein of 35 mg/dl. The tests for human immunodeficiency viruses (HIV) and human papillomavirus (HPV) were all negative.

She was lethargic yet, because that her mental status and nystagmus, and given the patient's findings, the differential diagnosis at the time was toxoplasmosis, fungal, or bacterial meningitis or abscess, CNS lymphoma, Cryptococcus, or demyelinating disease. She was admitted to neurology ward.

In neurology ward, brain magnetic resonance imaging (MRI) was done, and that was normal. Electroencephalography (EEG) had done, and the conclusion was some paroxysm of disorganization without significant epileptiform discharge (Figures 1 and 2).

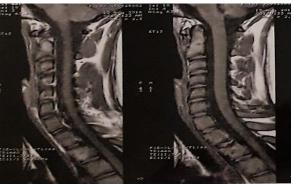

Figure 1. Cervical magnetic resonance imaging (MRI)

The neurologist, with high suspicions to demyelination disorders, started the treatment for the patient as 5-day regime of high-dose methylprednisolone; and on the 3rd day of her hospitalizations, the neurologic deficit of patients began to improve.

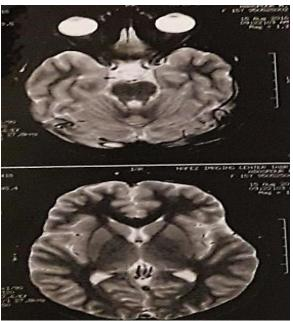

Figure 2. Brain magnetic resonance imaging (MRI)

Patient's diagnosis was ADEM, and she was discharged from the hospital after 5 days; until 6 months after her sickness, she did not have any CNS signs or symptoms.

Discussion

ADEM is a poorly understood neurological illness with significant long-term consequence.

White et al. present a case of ADEM post appendicitis in a middle-aged woman, with a position response to intravenous immune globulin (IVIG) therapy. Significant cognitive and physical impairment is common squeal of ADEM.⁶

The post-infection and post-vaccination encephalomyelitis may make up about three quarters of cases with ADEM.⁷ Post-vaccination ADEM is associated with several vaccines such as rabies, diphtheria-tetanus-polio, smallpox, measles, and mumps; the relationship with hepatitis B vaccine remains unclear.⁸

Patients typically present with a rapid deterioration of symptoms including altered mental status, motor deficits, ataxia, nystagmus, seizures, and headache. It is proposed to occur due myelin autoantigens (myelin basic protein, proteolipid protein, and myelin oligodendrocyte protein) sharing antigens with those of an inciting pathogen. These infectious antibodies cross-react with myelin autoantigens, and result in diffuse encephalomyelitis.⁹

After several days or weeks, clinical signs and symptoms usually include altered consciousness and multifocal neurological disturbance.

Typically, initial therapy for ADEM is Corticosteroids; intravenous steroids are usually given over a course of 5-7 days,

References

- **1.** Lucas J. An account of uncommon symptoms succeeding the measles; with some additional remarks on the infection of measles and small pox. Lond Med J 1790; 11(Pt 4): 325-31.
- 2. Leake JA, Albani S, Kao AS, Senac MO, Billman GF, Nespeca MP, et al. Acute disseminated encephalomyelitis in childhood: Epidemiologic, clinical and laboratory features. Pediatr Infect Dis J 2004; 23(8): 756-64. DOI: 10.1097/01.inf.0000133048.75452.dd

followed by course of oral steroids. Following steroid treatment, most patients start to recover over several days, and within 6 months of an ADEM attack, the majority of them will have complete or near to complete recoveries. Some patients may not respond to steroid, which should be treated with IVIG. Plasmapheresis (plasma exchange) is another treatment that can be used to reduce immune activity; chemotherapy drugs may be used in only very severe cases of ADEM.¹⁰.

Conclusion

In patients who came to the emergency department with neurologic deficit, the physician must think about ADEM although it is rare; it is important to rapidly initiate the treatment to control it easily.

Acknowledgments

We specially thanks to Dr. Samad Shams Vahdati, for his guide and help.

Authors' Contribution

SNA, case presentation; SS, case management and treatment; SP, critic and writing; MP, supervise and manage.

Funding

There is not any fund support.

Conflict of Interest

Authors have no conflict of interest.

Ethical Approval

To report this case, we got inform consent from the patient and her father.

- 3. de Seze J, Debouverie M, Zephir H, Lebrun C, Blanc F, Bourg V, et al. Acute fulminant demyelinating disease: A descriptive study of 60 patients. Arch Neurol 2007; 64(10): 1426-32. DOI: 10.1001/archneur.64.10.1426
- **4.** Poser CM. Disseminad vasculomyelinopathy. A review of the clinical and pathologic reactions of the nervous system in hyperergic diseases. Acta Neurol Scand 1969; (S37): 7-44.
- 5. Reik L. Disseminated vasculomyelinopathy: An

- immune complex disease. Ann Neurol 1980; 7(4): 291-6. DOI: 10.1002/ana.410070402
- **6.** White LD, White LK, Baxter DF, Melhuish TM. Adult onset acute disseminated encephalomyelitis following appendicitis: A case report. J Neurol Neurosci 2016, 7:S3. DOI: 10.21767/2171-6625.1000123
- Huynh W, Cordato DJ, Kehdi E, Masters LT, Dedousis C. Post-vaccination encephalomyelitis: Literature review and illustrative case. J Clin Neurosci 2008; 15(12): 1315-22. DOI: 10.1016/j.jocn.2008.05.002
- **8.** Schattner A. Consequence or coincidence? The occurrence, pathogenesis and significance of

- autoimmune manifestations after viral vaccines. Vaccine 2005; 23(30): 3876-86. DOI: 10.1016/j.vaccine.2005.03.005
- Kahn R, Dermarkarian C, Crocco E, Yeaney G, Williams M. Acute disseminated encephalomyelitis (ADEM) secondary to neurosyphilis. Clinical Medical Reviews and Case Reports 2016; 3(11): 143. DOI: 10.23937/2378-3656/1410143
- 10. National Institute of Neurological Disorders and Stroke, Cleveland Clinic. Publications [Online]. [cited 2014]; Available from: URL: https://my.clevelandclinic.org/departments/neurological/medical-professionals/publications